Anatomical Terms

I. Anatomic Variation

- Not everyone is exactly the same
- Different races, hair color, eye color, sex, height, body type, etc.
- People have _____ anatomy!

II. Directional Terms

- Used to describe the "_____" or "_____" of one organ compared to another
 - o More "scientific" way of saying that your heart is "above your stomach,

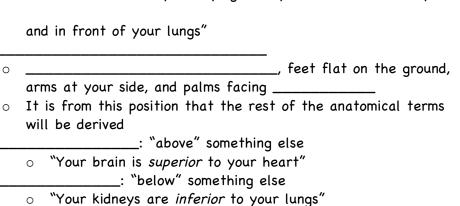

____: towards your front

- Your nose is anterior to your ears.
 towards your back
 Your ears are posterior to your nose.
- · _____: closer to the trunk or attachment point
 - The elbow is proximal to the shoulder.
- _____: farther from the point or attachment point
 - The wrist is distal to the shoulder.
- toward the brain or spinal cord
 - The spinal cord is central to the limbs
- _____ away from the brain or spinal cord (toward the limbs)
 - The arms are peripheral to the spinal cord
- _____: Close to the body _____ (when looking from the inside towards the skin)
 - "You can see superficial scars and bruises because they're on the surface"
- · _____: Closer to the _____

(farther from the surface of the body)

- "Bones are deep to the muscle"
- _____: Towards the _____ o "Your heart is *medial* to your lungs"
- ______: Away from the middle (toward ______)
 - "Your arms are lateral to your heart"

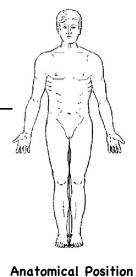

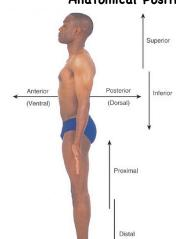

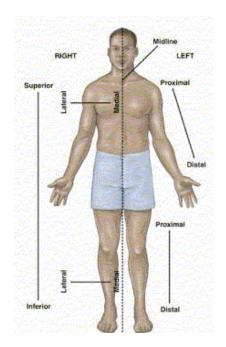

• = body laying	
 "When you are laying on your back, you are suping 	ne" Supine
 = body laying 	
 "When you are laying on stomach, you are prone" 	
	Prone
III. Planes of the Body	
 A (Median) Plane 	Sagittal plane
Divides into	Coronal plane
 Midsaggital Plane - passes through the midline 	
 Parasaggital Plane - passes through to one side of 	Transverse plane
the midline	
o B (Coronal) Plane	
 Divides body into 	sections
o C (Horizontal) Plane	
 Divides the body into 	portions
IV. Regions of the Body	
A. Axial Region - Cephalic (Head)	
ANTERIOR	
•	head
•	forehead
•	- eye
•	
-	
•	limited to your tace
POSTERIOR the back of your board	
the back of your head	()
Axial Region - Cervical (Neck)	(7.7)
•: front of your neck	(3)
•: back of your neck	
Axial Region - Torso or Thoracic (Chest)	
ANTERIOR	([- [] -])
• abdomen	[M]]
• breast	124
•	/ 1/2 - 1/2
chest, the sternum	
• area around your breast	/// ~ 1//
• ribs	611 1115
• groin	Sull land
• – reproductive organs	
• hip	

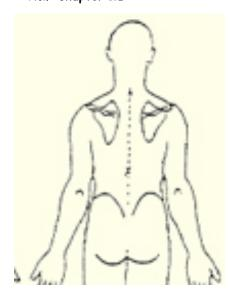

Axial Region - Torso or Thoracic (chest)

\sim	~~		~ T	20
ப	05	<i>1</i> L	יט	טוו
_	しノこう		-1	いへ

- _____ the back
 _____ area of your spine (on your back)
 _____ area between both of your shoulder blades (on your back)
 _____ lower back
 _____ between hips
- •_____: between the anus and the pubic arch

B. Appendicular Region - Upper Limb

- •______ point of shoulder •_____ - arm
- •_____ front of elbow
- •_____ elbow
- •_____ forearm
- •______ palm
- _____ Armpit
- •_____ fingers

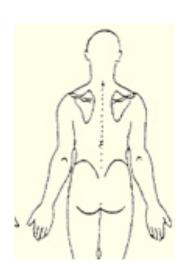

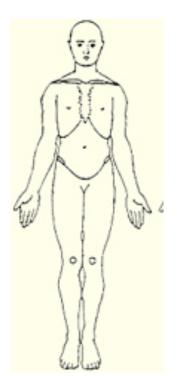

Appendicular Region - Lower Limb

- •_____ buttocks
- •_____ thigh
- •_____ back of knee
- _____ knee
- •_____ leg
- •_____ sole of foot
- •_____ foot

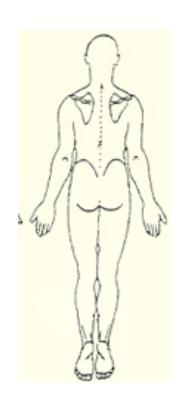

V. Body Cavities

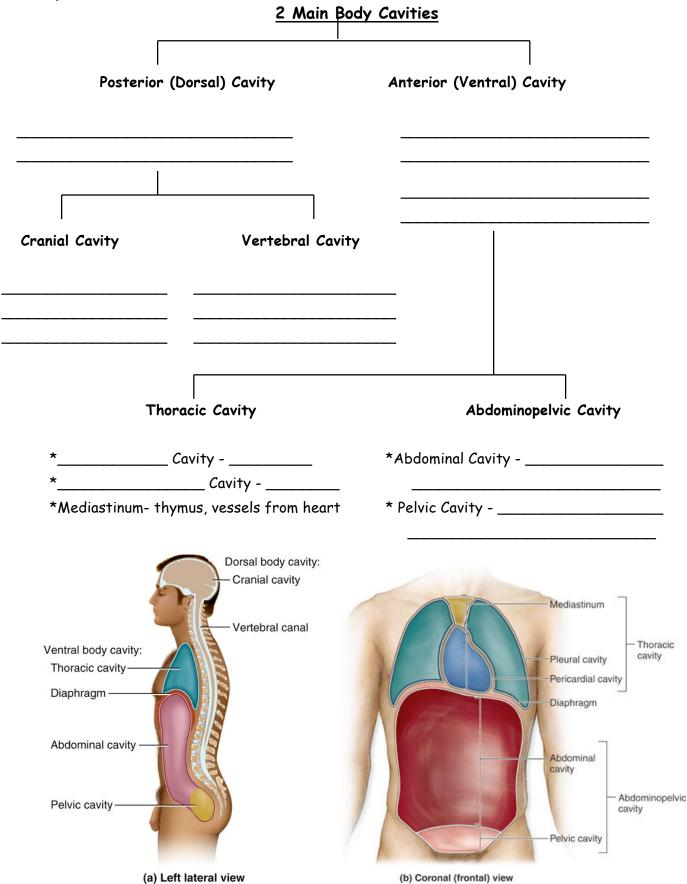

(b) Coronal (frontal) view